

# Visual loss of central origin

# Perda visual de origem central

## Luciana da Cruz Noia<sup>1,2</sup>

1. Ambulatório de Neuroftalmologia, Universidade Federal de São Paulo, São Paulo, SP, Brazil.

2. Pronto Socorro de Oftalmologia, Hospital São Paulo, Escola Paulista de Medicina, Universidade Federal de São Paulo, São Paulo, SP, Brazil.

A 61-year-old man with a history of sudden and painless lower visual field defected for approximately 7-8 months.

General systemic complaints: the patient denied nausea, vomiting, or alterations in strength, sensitivity, or speech.

The patient denied any previous history of ophthalmic diseases.

Personal history: systemic arterial hypertension, diabetes mellitus.

### **On examination**

Visual acuity: 20/20 in both eyes (OU). Pupillary reflexes present and symmetrical, with no relative afferent pupillary defect. External ocular muscles: no changes. Intraocular pressure: 14mmHg in OU. Biomicroscopy without changes. Fundus: no changes.

# **Complementary tests**

The visual field showed lower left quadrantanopia, sparing the macula (Figure 1). Optical coherence tomography of the nerve-fiber and ganglion-cell layers was within normal parameters. Magnetic resonance imaging showed an area of encephalomalacia superior to the right calcarine sulcus (Figure 2).

### DISCUSSION

The presence of a left-homonymous defect in the visual field locates the defect as postchiasmatic to the right. The absence of pupillary defect and the absence of loss of nerve-fiber layer localizes the defect as postgeniculate. Inferior quadrantanopias are commonly found in parietal optic radiation lesions.

Corresponding author: Luciana da Cruz Noja, E-mail: Luciana.noja@unifesp.br Received on: June 5, 2023. Accepted on: Aug 15, 2023.

Funding: No specific financial support was available for this study. Conflict of interest: None of the authors have any potential conflict of interest to disclose.

How to cite: Noia LC. Visual loss of central origin. eOftalmo. 2023;9(4):154-6.

CC BY This content is licensed under a Creative Commons Attribution 4.0 International License.

DOI: 10.17545/eOftalmo/2023.0045





Figure 1. Visual field.

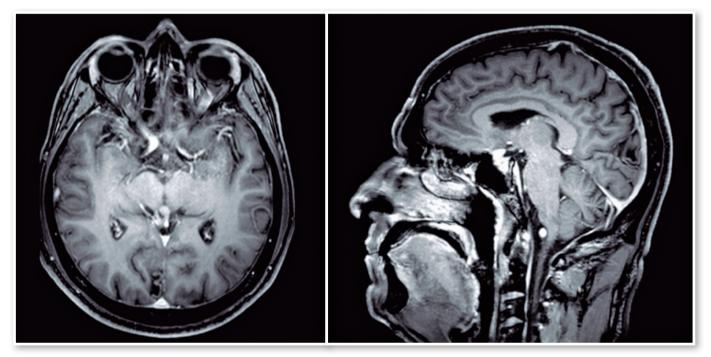

Figure 2. Magnetic resonance imaging.

However, the fact that this lesion spares the macula leads one to think of an occipital cortical lesion superior to the calcarine fissure, which was confirmed on imaging<sup>1</sup>.

### REFERENCES

 Levin LA chapter 12 - Topical Diagnosis of Chiasmal and Retrochiasmal Disorders. In Miller N, Subramanian P, Patel V, editores. Walsh and Hoyt clinical neurophthalmology - The essentials. Philadelphia: Wolters Kluwer; 2005. P 503-573



# **AUTHOR INFORMATION**



» **Luciana da Cruz Noia** https://orcid.org/0000-0003-2674-051X http://lattes.cnpq.br/7297139417211310

eOftalmo. 2023;9(4):154-6.